Patient 1:

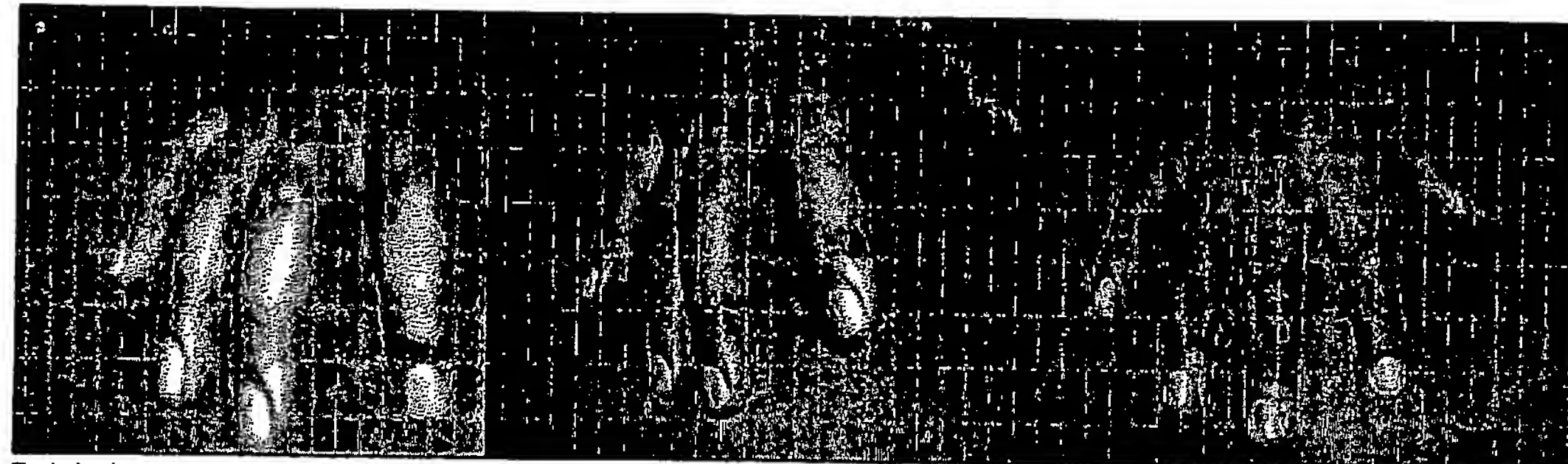

Initial

Visit 1

Visit 2

Patient 2:

Initial

Visit 1

Visit 2

Patient 3



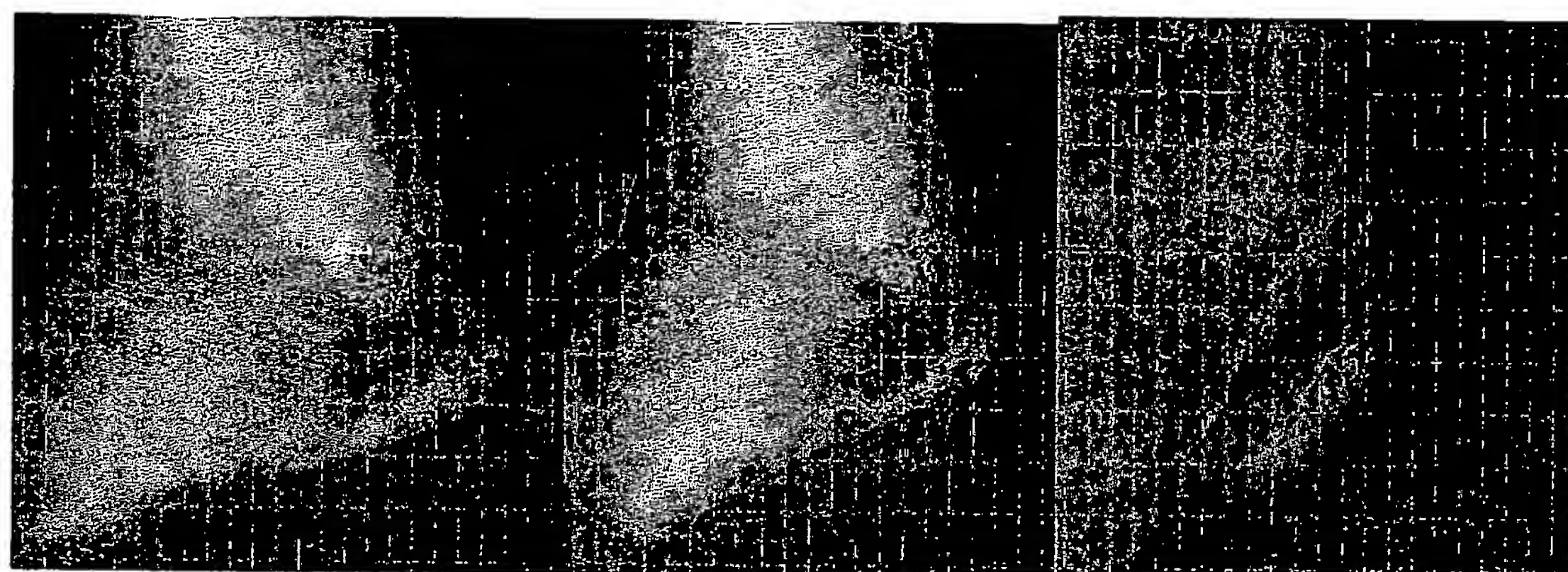

Initial

Visit 1

Visit 2

**Figure 1: Improvement in psoriasis lesions –Patient 1, Patient 2, Patient 3.
Photographs show initial lesion and lesion appearance at 4 week intervals**

Patient 4



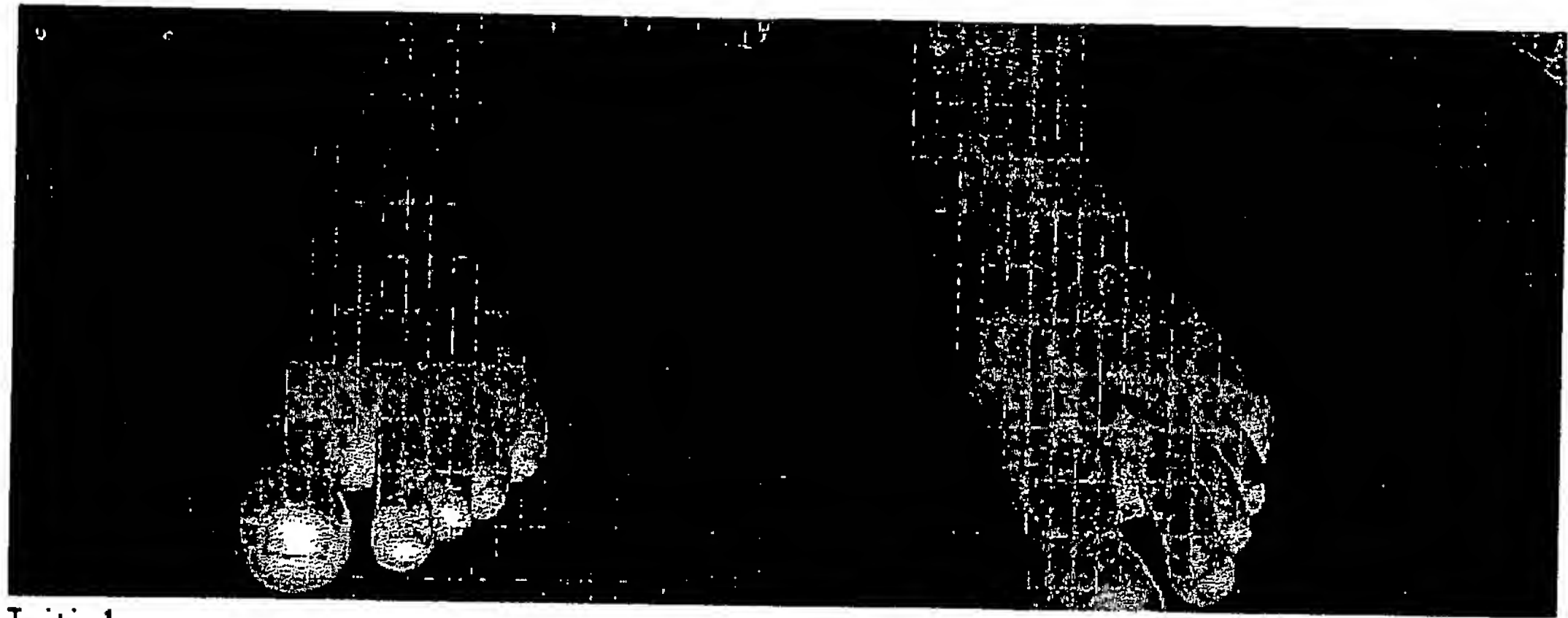

Initial

Final visit

Patient 5

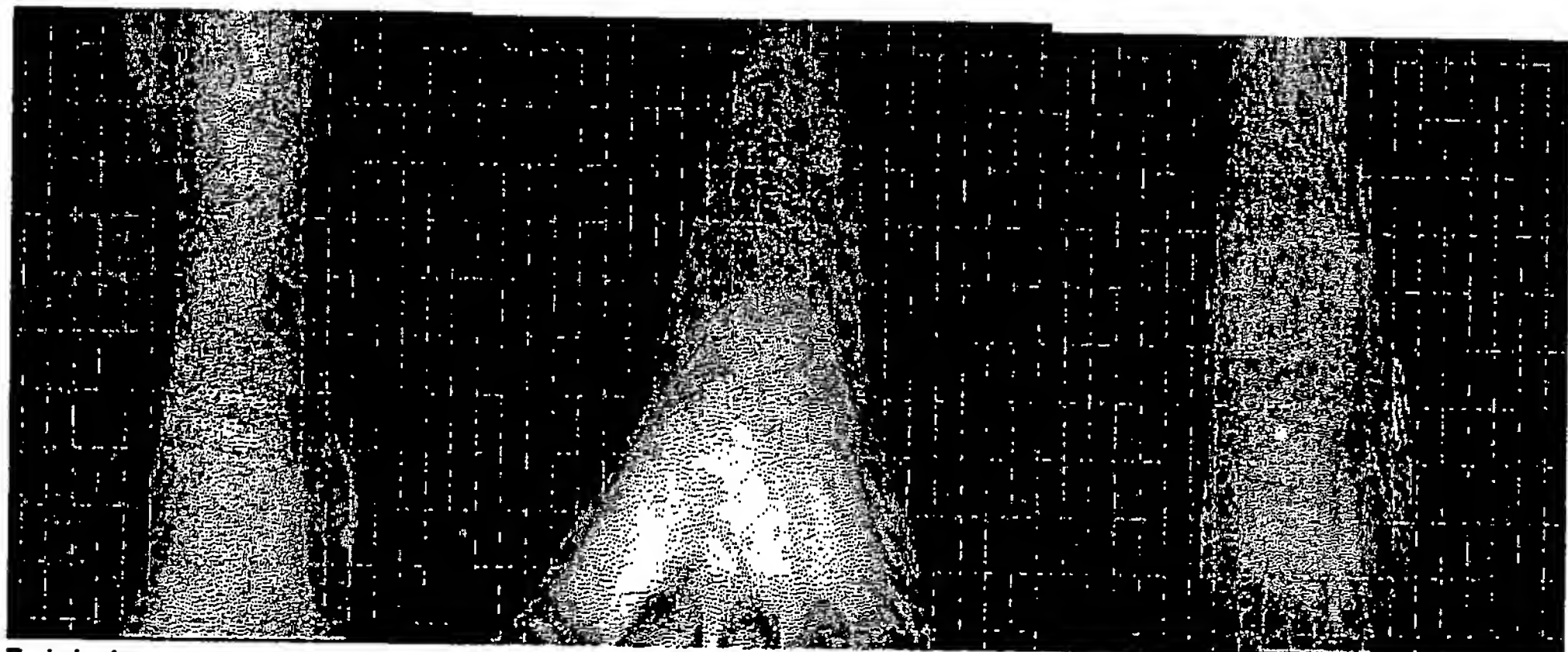

Initial

Visit 1

Visit 2

Patient 6

Initial

Visit 2

Figure 2: Improvement in psoriasis lesions –Patient 4, Patient 5, Patient 6. Photographs show initial lesion and lesion appearance at 4 week intervals

Patient 7



Initial

Visit 2

Patient 8



Initial

Visit 2

Patient 9

Initial

Visit 2

Figure 3: Improvement in psoriasis lesions –Patient 7, Patient 8, Patient 9. Photographs show initial lesion and lesion appearance at 4 week intervals

Patient 10



Patient 11



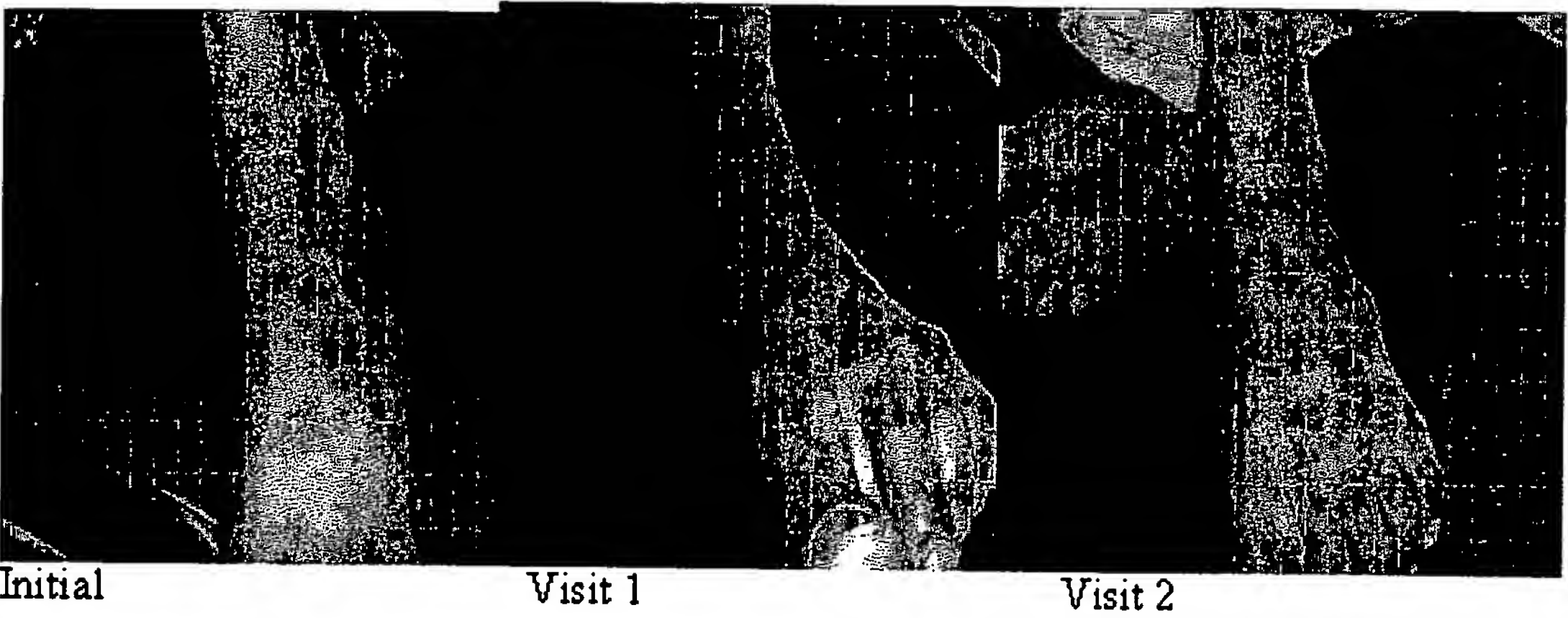

Patient 12

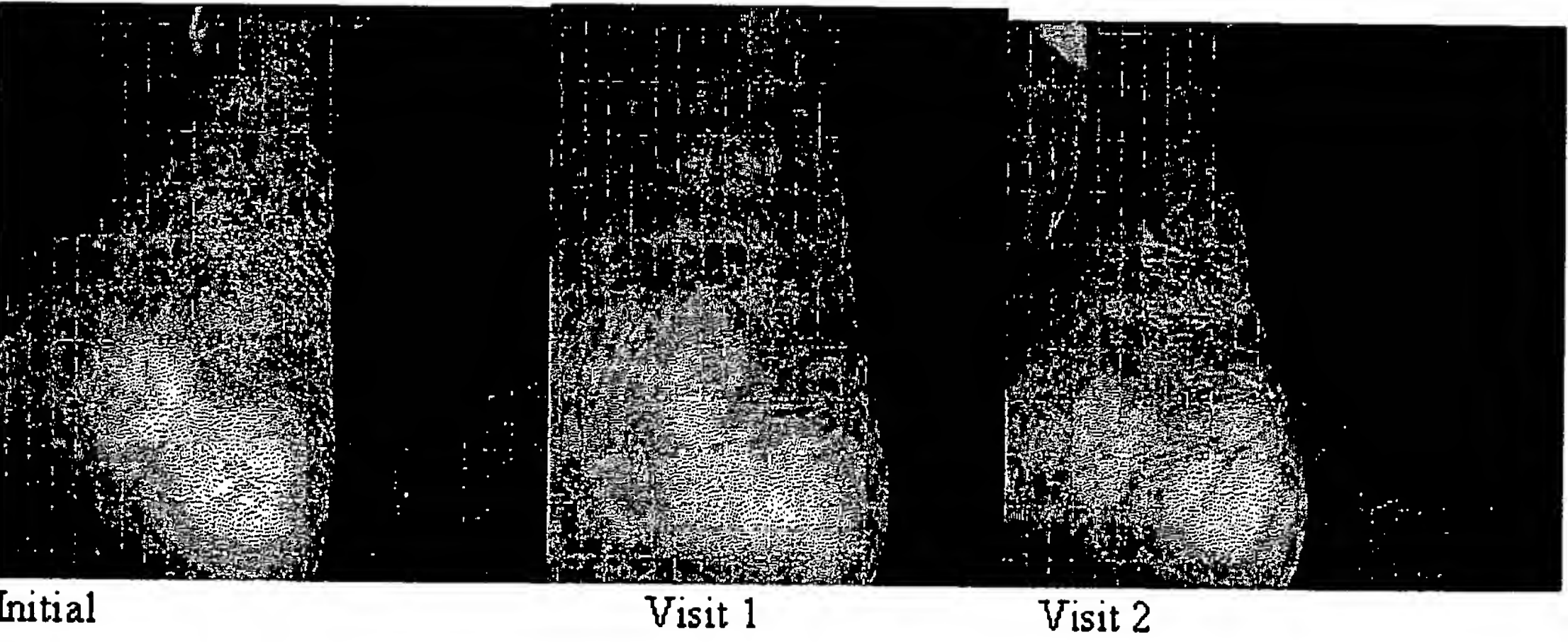

Figure 4: Improvement in psoriasis lesions –Patient 10, Patient 11, Patient 12. Photographs show initial lesion and lesion appearance at 4 week intervals